Muscles to Identify

Head

- Frontalis
- Occipitalis
- Orbicularis Oculi
- Zygomaticus
- Orbicularis Oris
- Mentalis
- Buccinator
- Platysma
- Masseter
- Temporalis



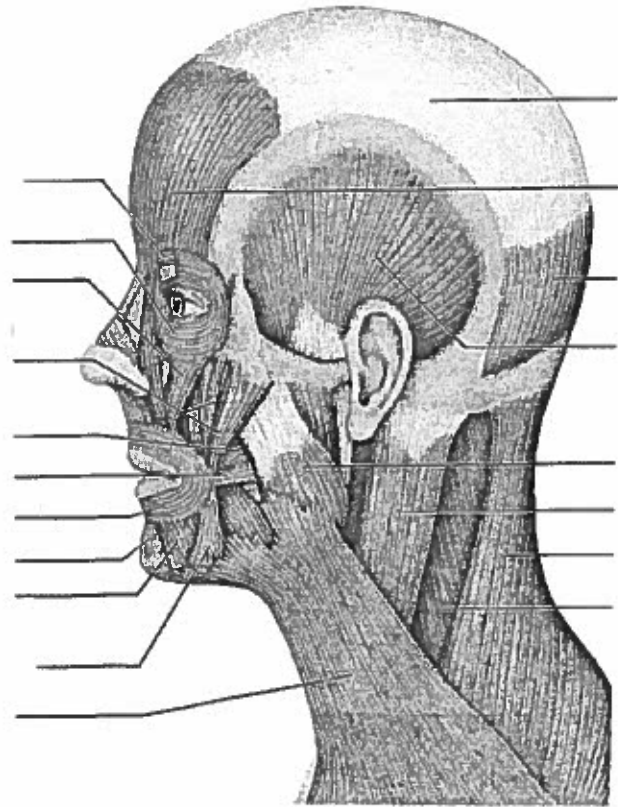

Neck

- Digastric
- Stylohyoid
- Mylohyoid
- Geniohyoid
- Sternohyoid
- Sternothyroid
- Thyrohyoid



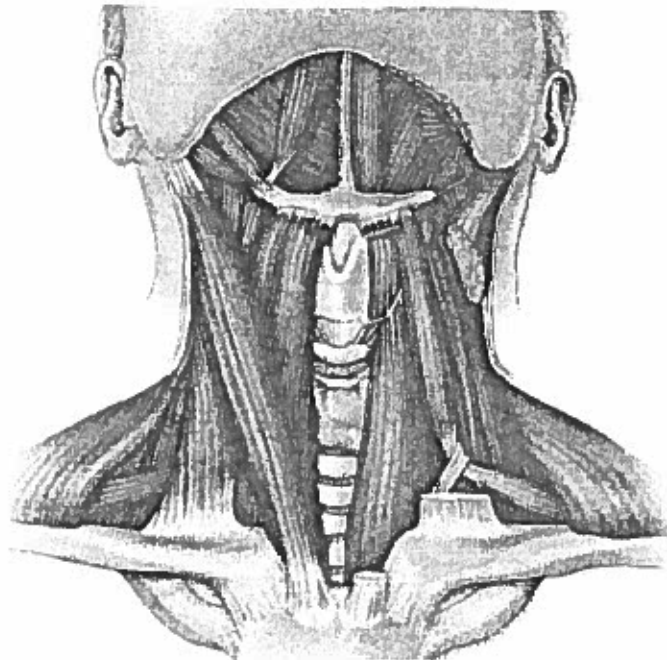

Shoulder

- Trapezius
- Deltoid
- Infraspinatus
- Teres Major
- Rhomboid
- Latissimus Dorsi
- Subscapularis



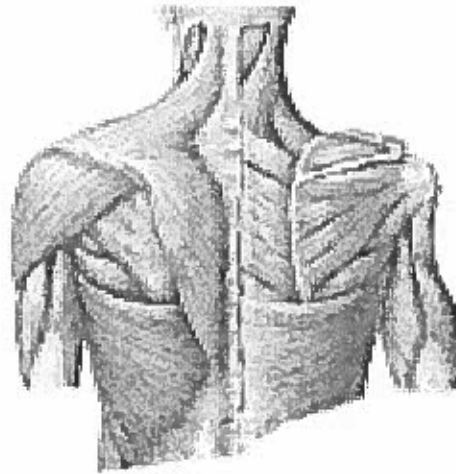

Thoracic

- Pectoralis Minor
- Pectoralis Major
- Serratus Anterior
- Intercostals
- Scalenes



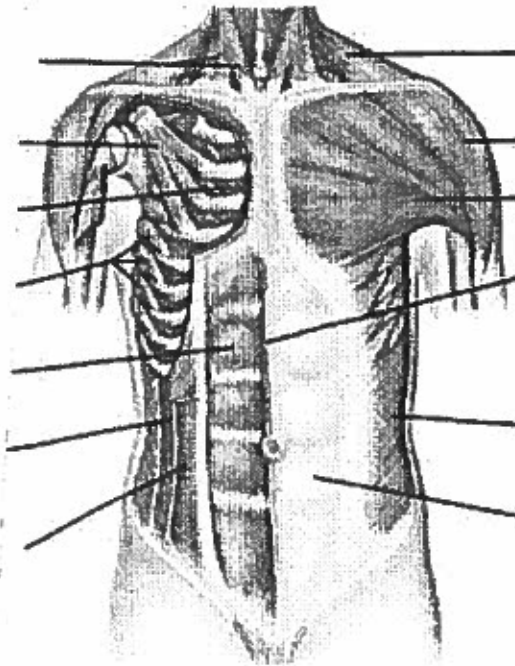

Abdomen

- Rectus Abdominis
- Transverse Abdominis
- External Oblique
- Internal Oblique



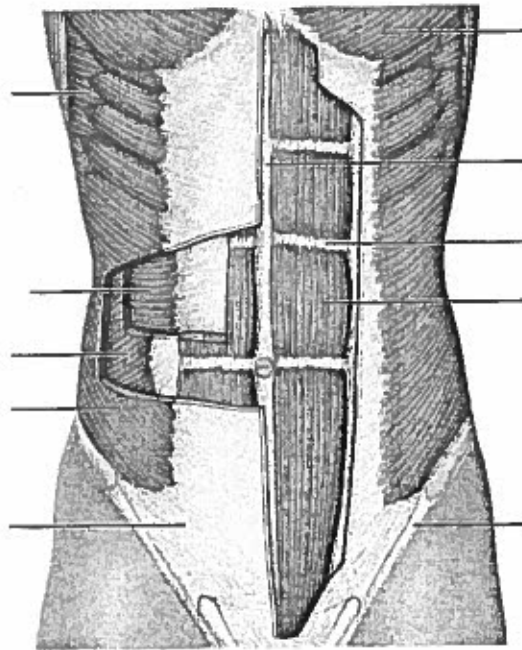

Back

- Longissimus
- Iliocostalis
- Spinalis
- Semispinalis
- Splenius



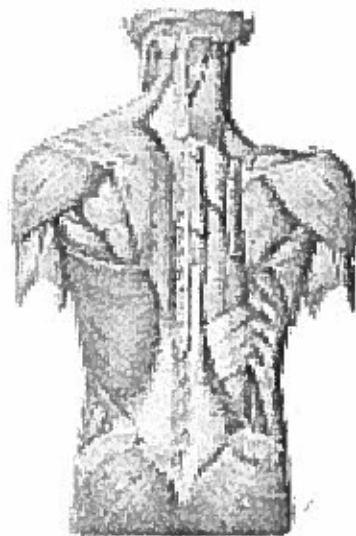

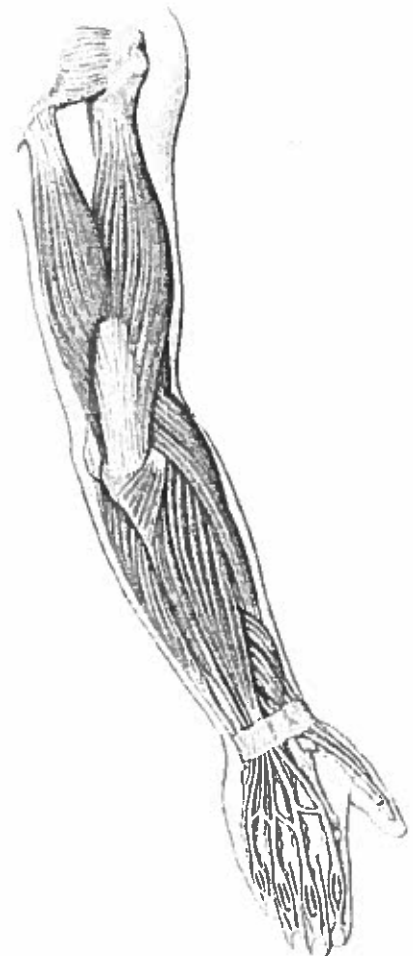

Triceps Brachii

Arm

- Biceps Brachii
- Brachialis
- Brachioradialis
- Extensor Carpi Radialis Longus
- Extensor Carpi Ulnaris
- Extensor Digitorum
- Supinator
- Abductor Pollicis Longus

Hip and Legs

Gluteus Minimus
Gluteus Maximus
Sartorius
Adductor Longus
Gracilis
Rectus Femoris
Vastus Medialis
Vastus Lateralis
Biceps Femoris
Semitendinosus
Gastrocnemius
Soleus
Tibialis Anterior



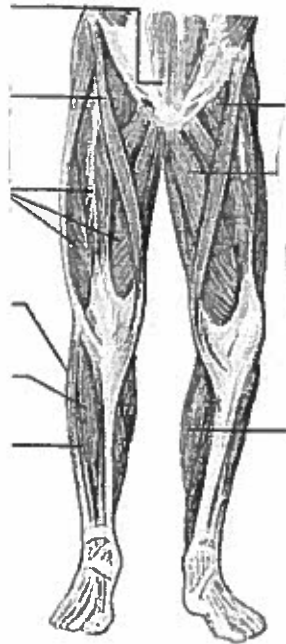

a. Anterior view



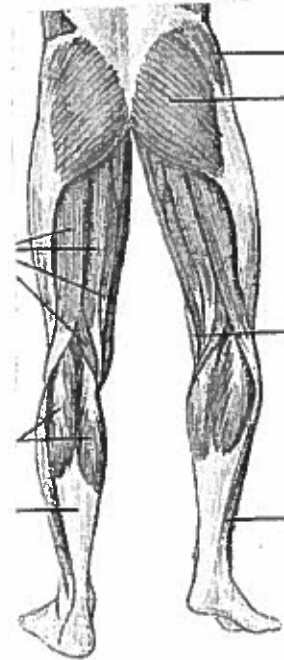

b. Posterior view